

Fig. 1

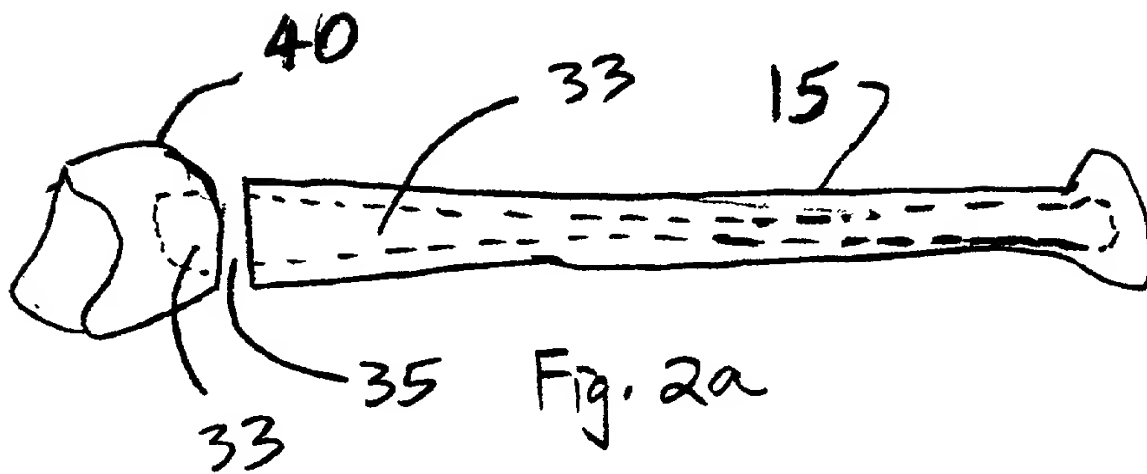

Fig. 2a

GENERIC FRACTURE CLASSIFICATION

DISTAL RADIUS

TYPE

(LAT) PATTERN (PA VIEW)

A
EXTRA ARTICULAR



Fig. 2b

B
MARGINAL

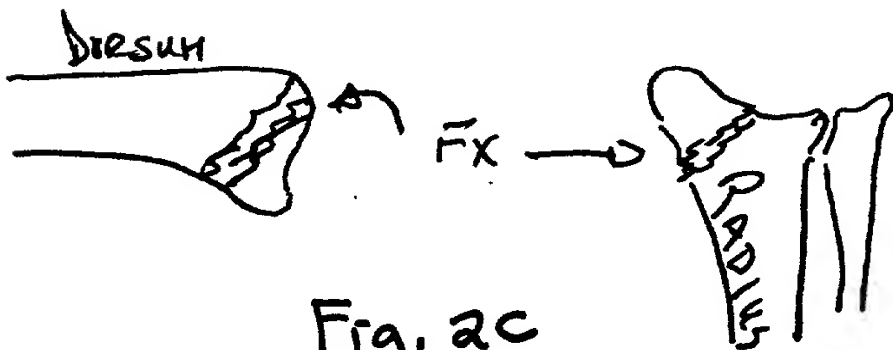

Fig. 2c

C
INTRA ARTICULAR

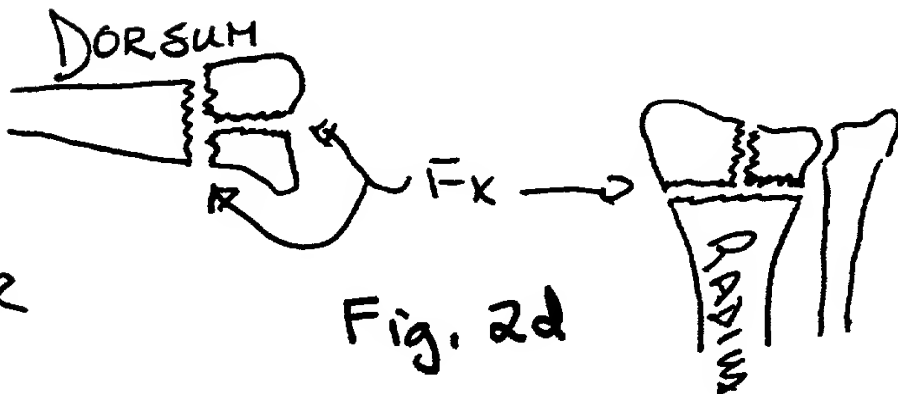

Fig. 2d



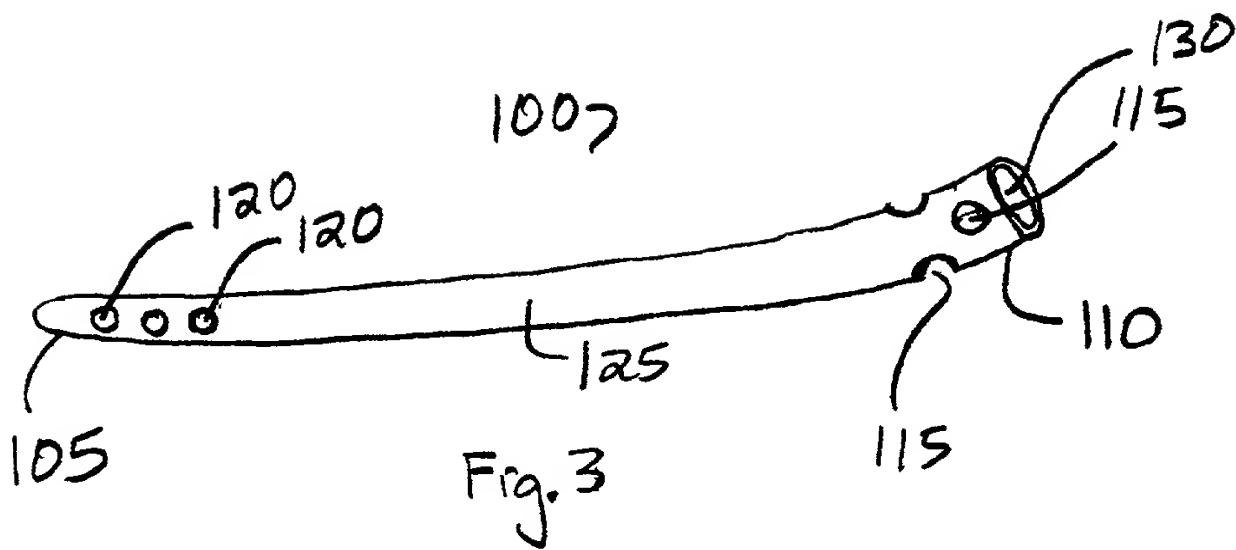

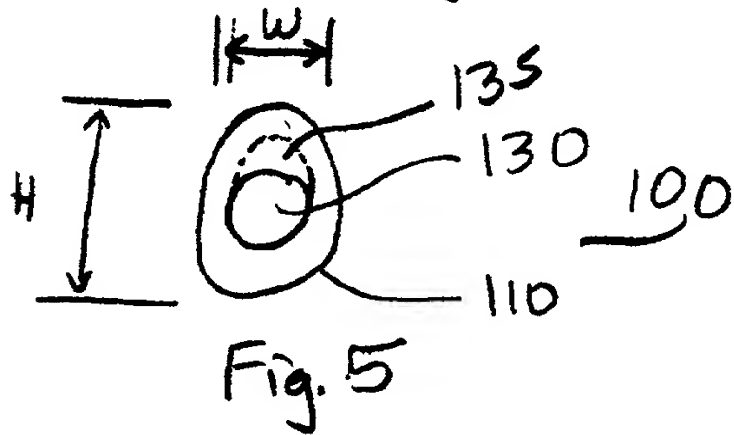

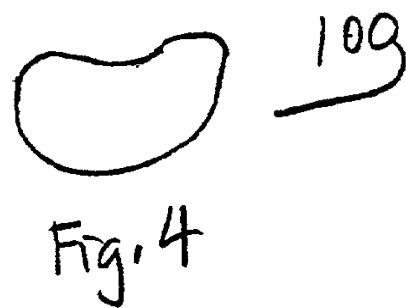

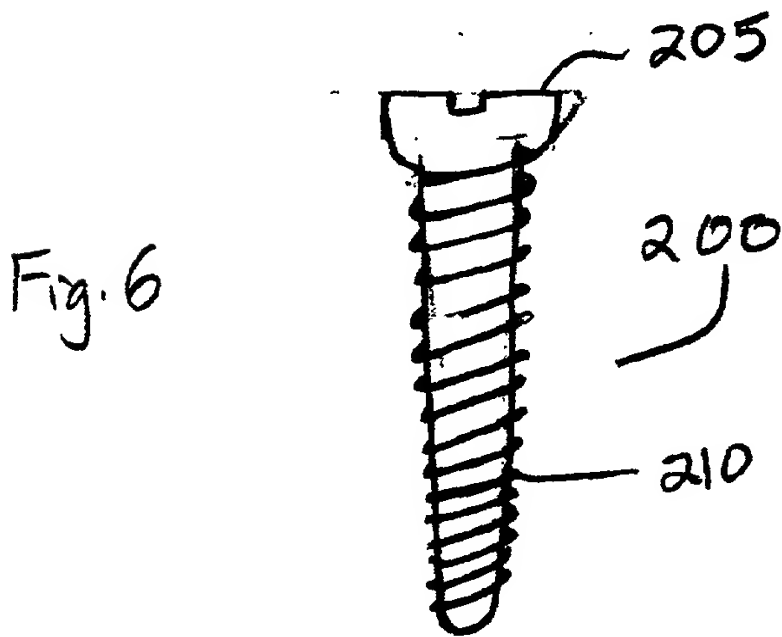

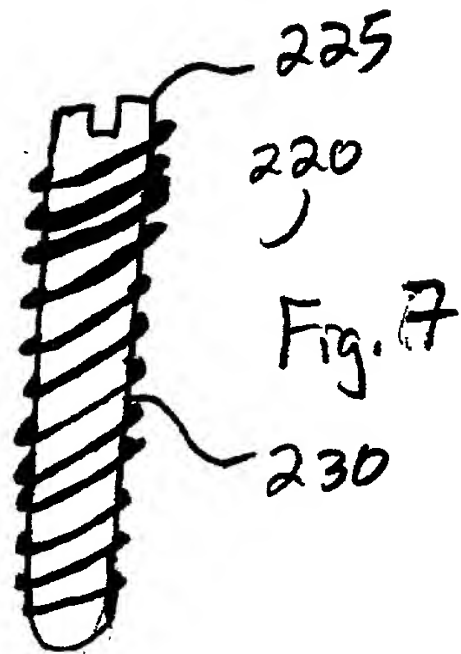

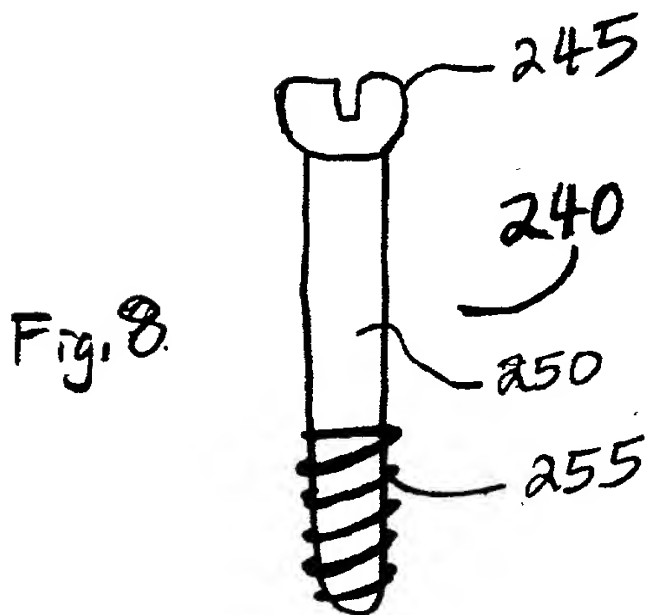

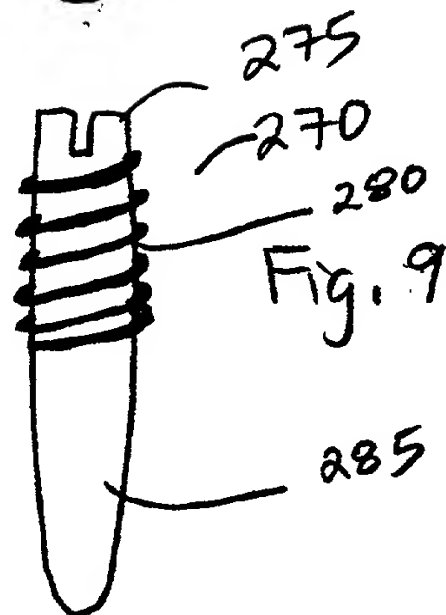

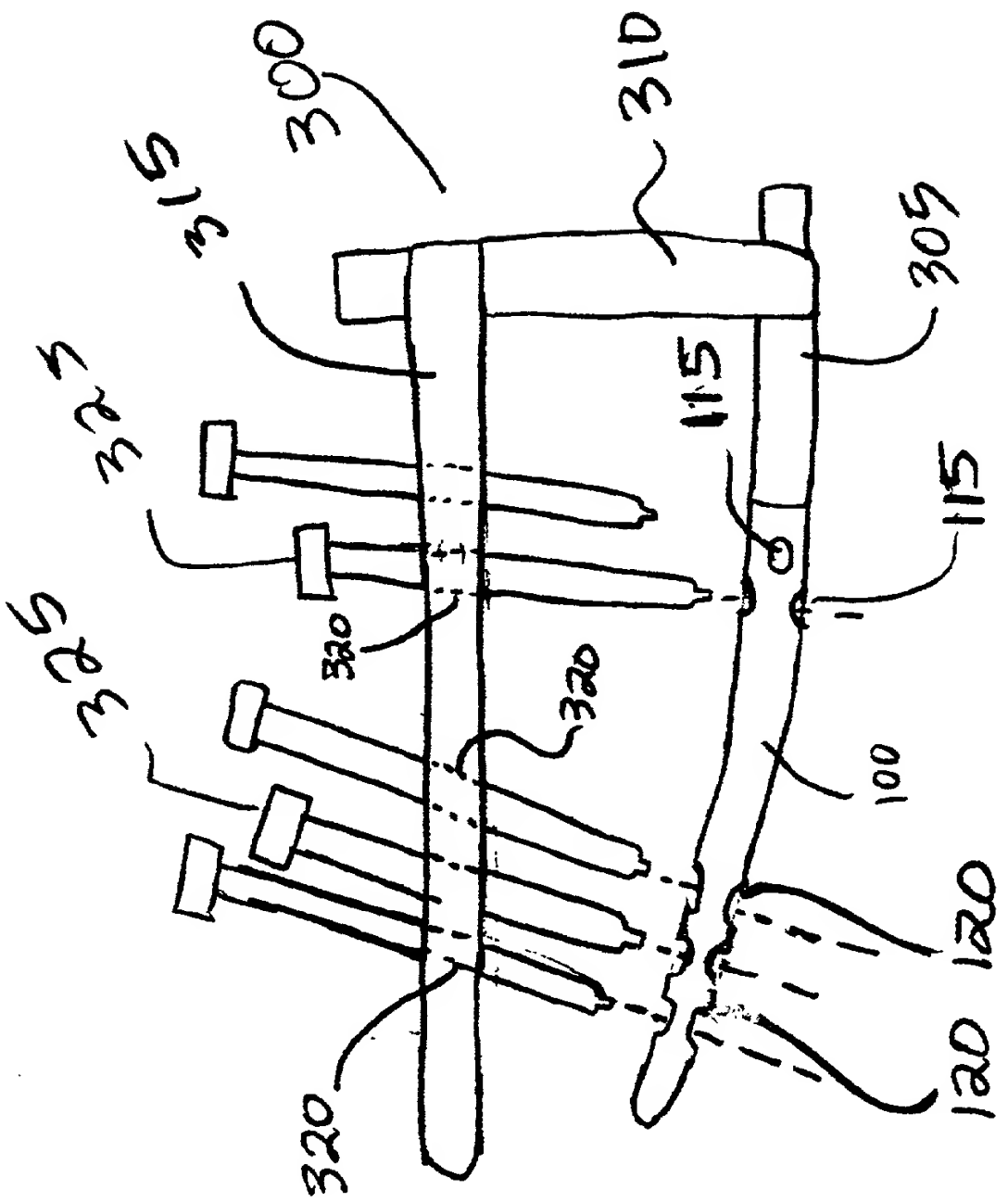

Fig. 10



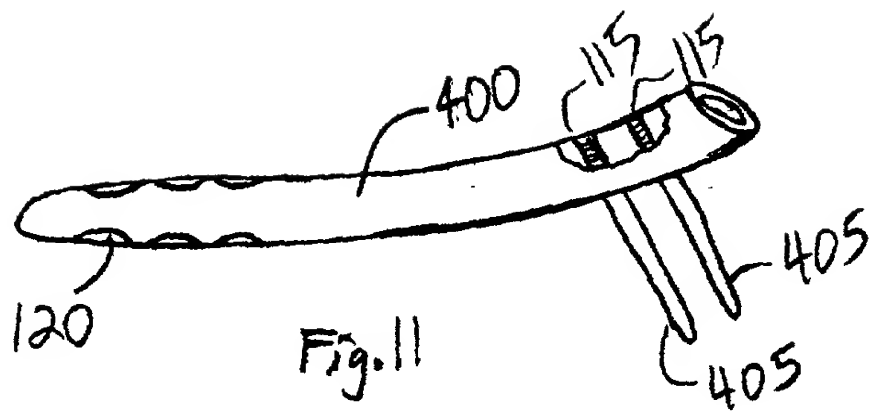

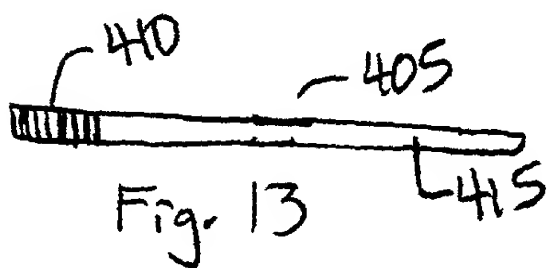

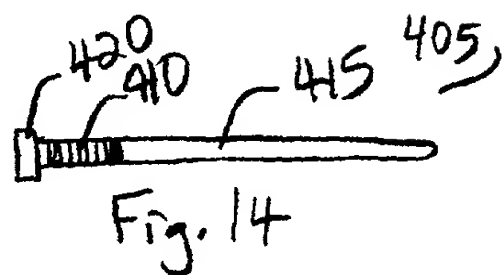

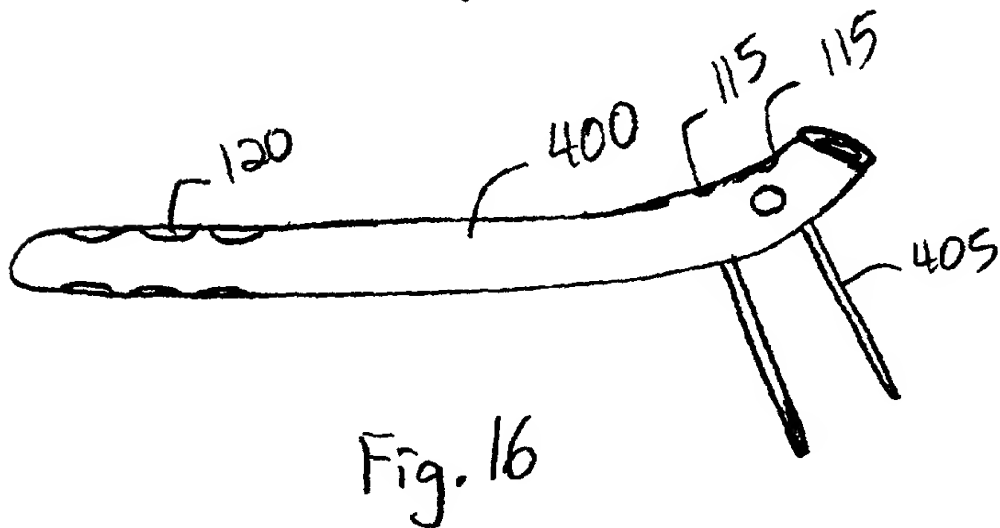

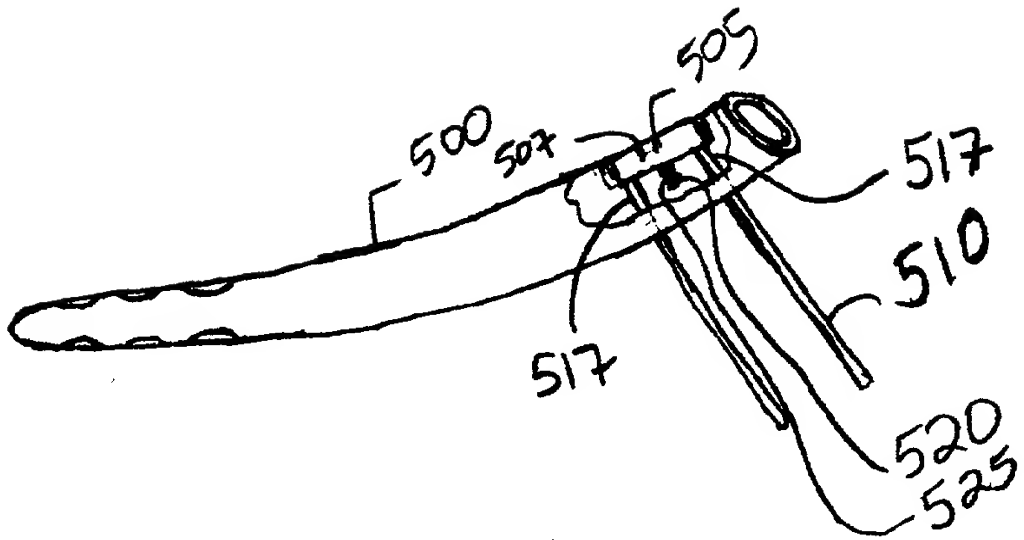

Fig. 17

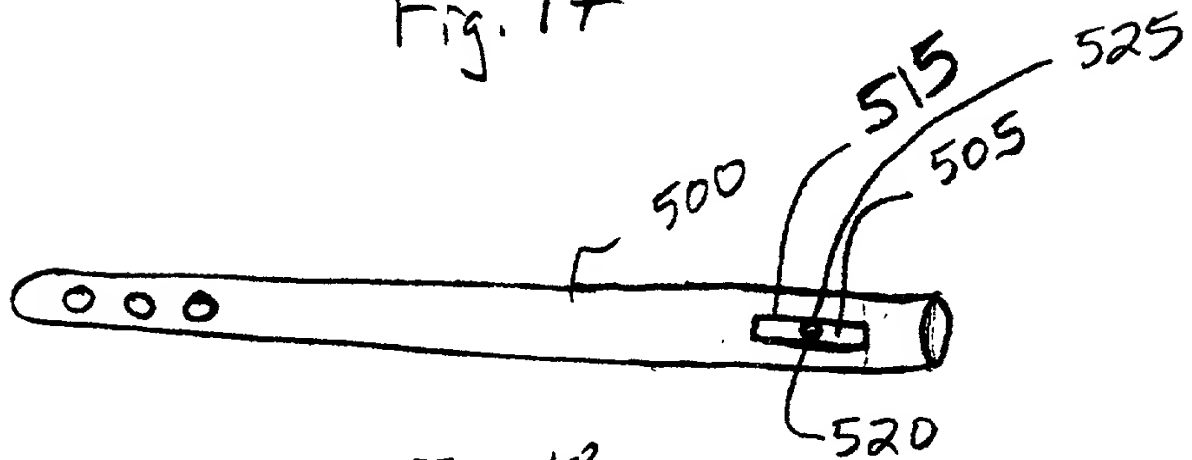

Fig. 18

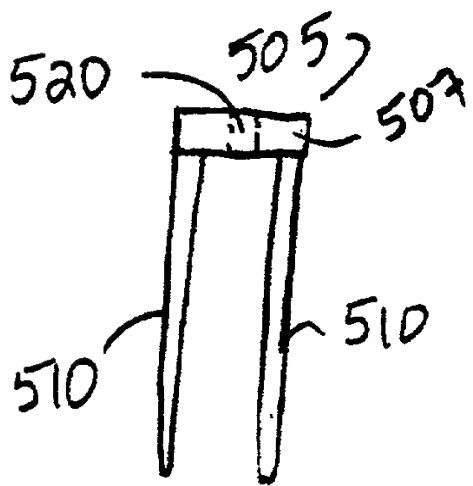

Fig. 19

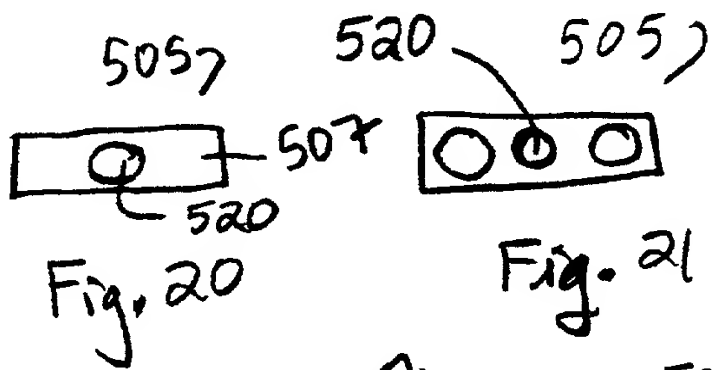

Fig. 20

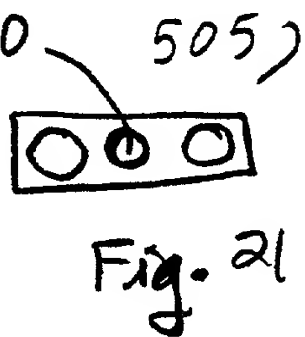

Fig. 21

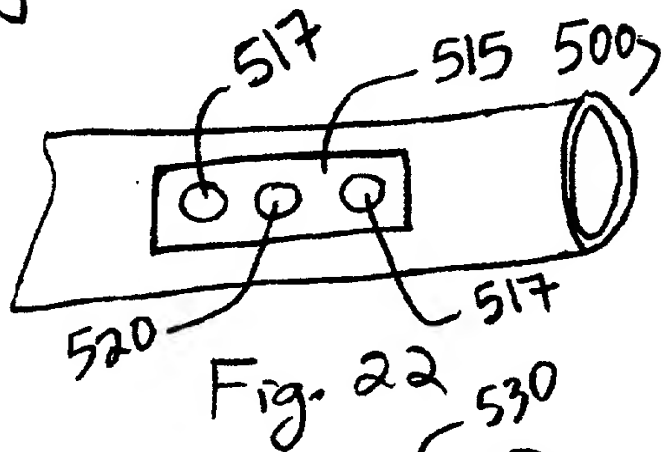

Fig. 22

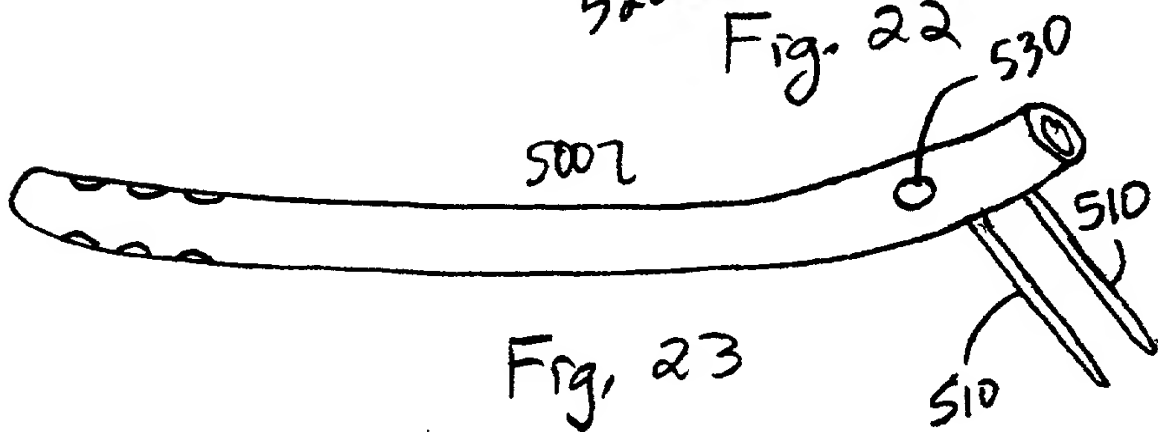

Fig. 23







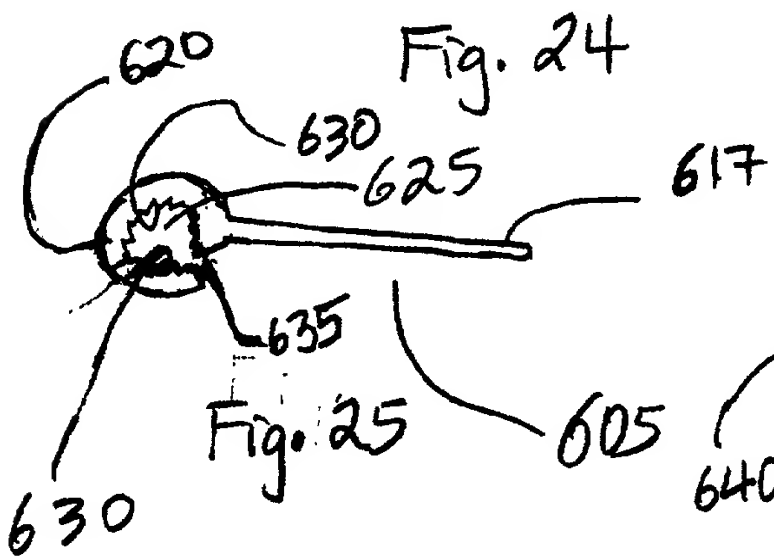

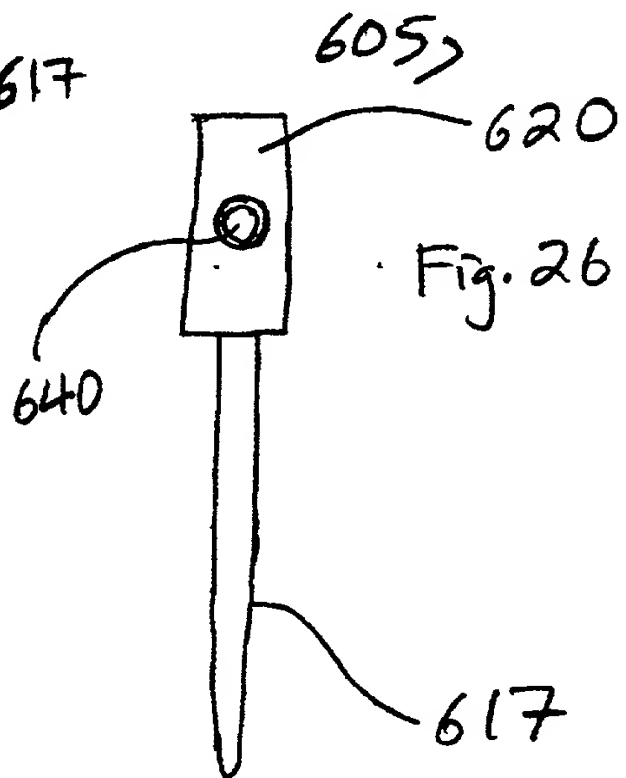

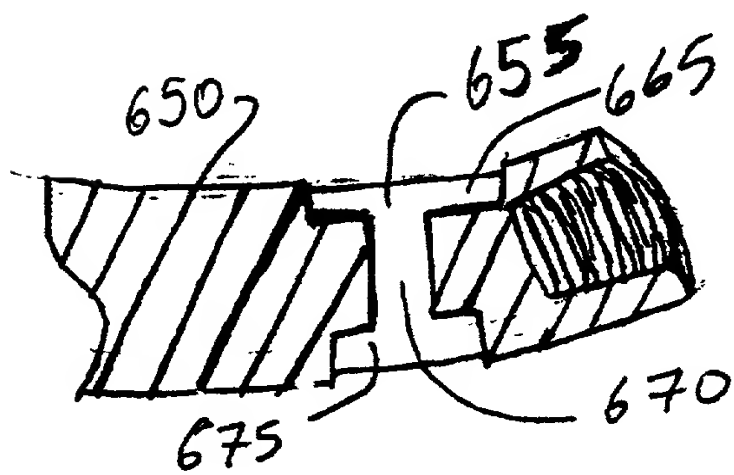

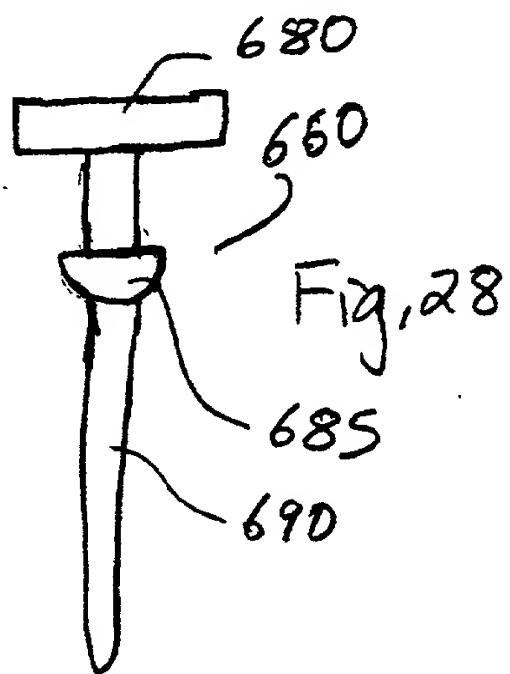

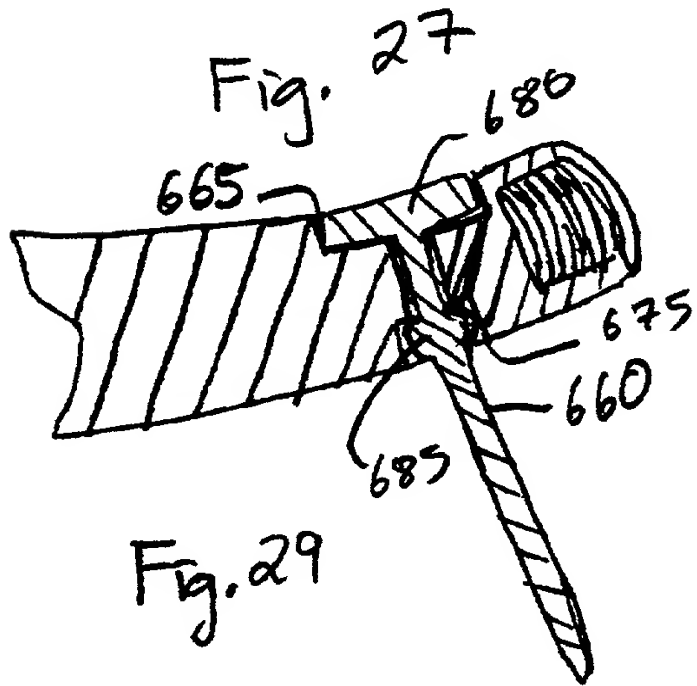

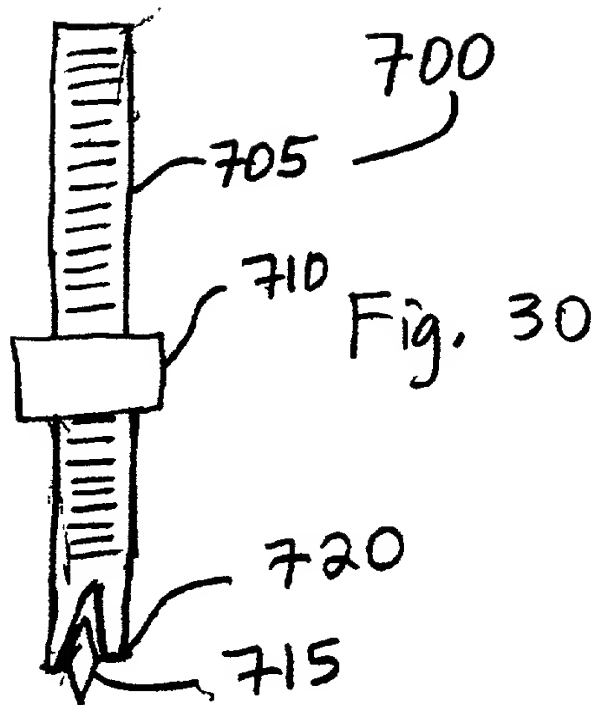

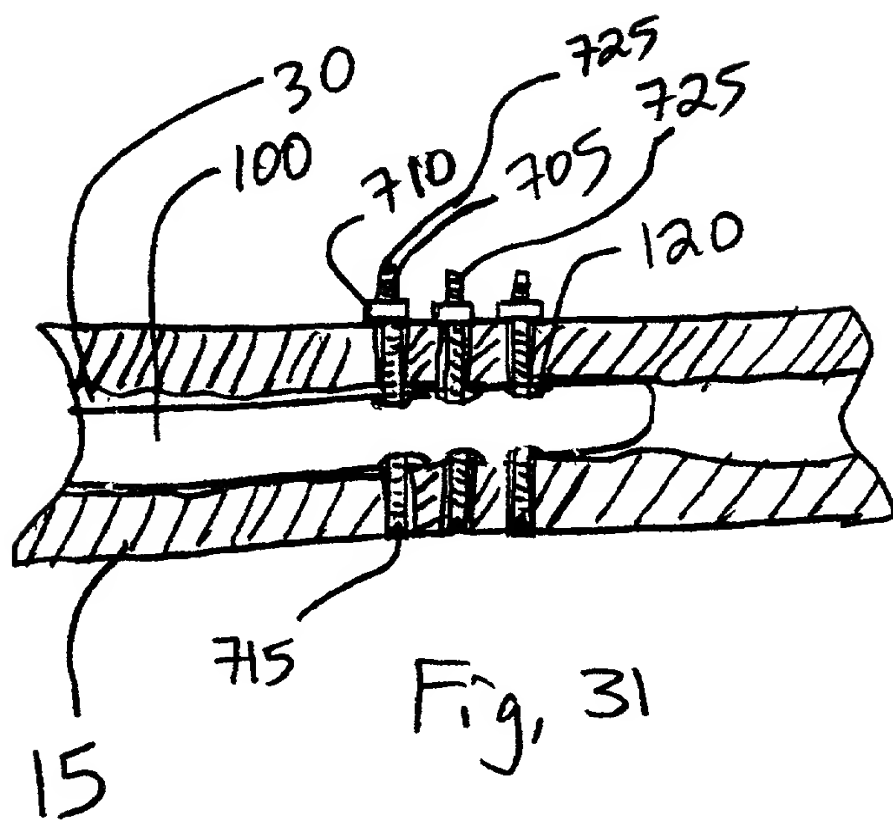

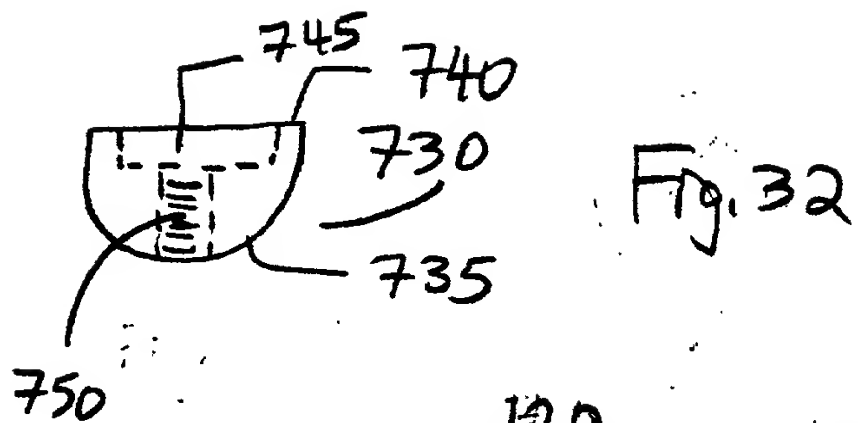

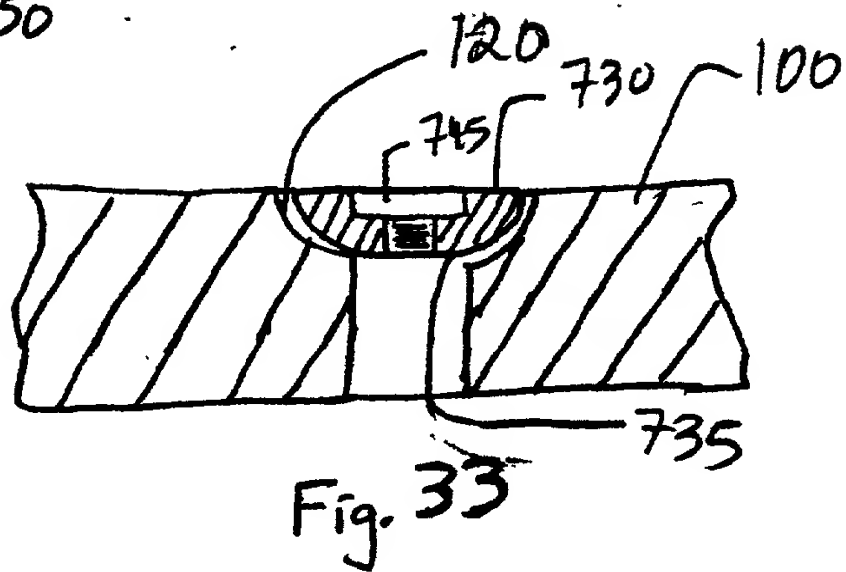

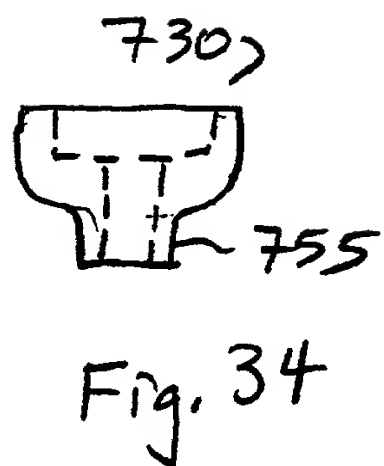

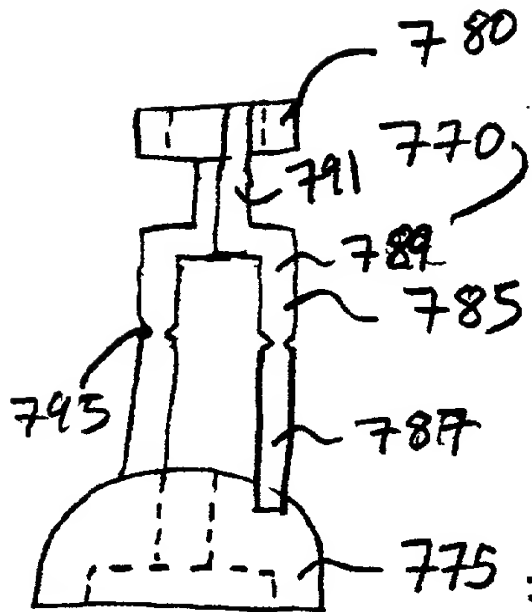

Fig. 35

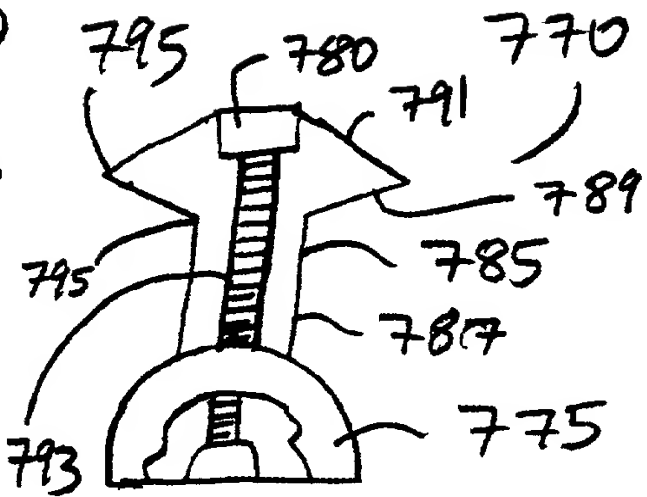

Fig. 36

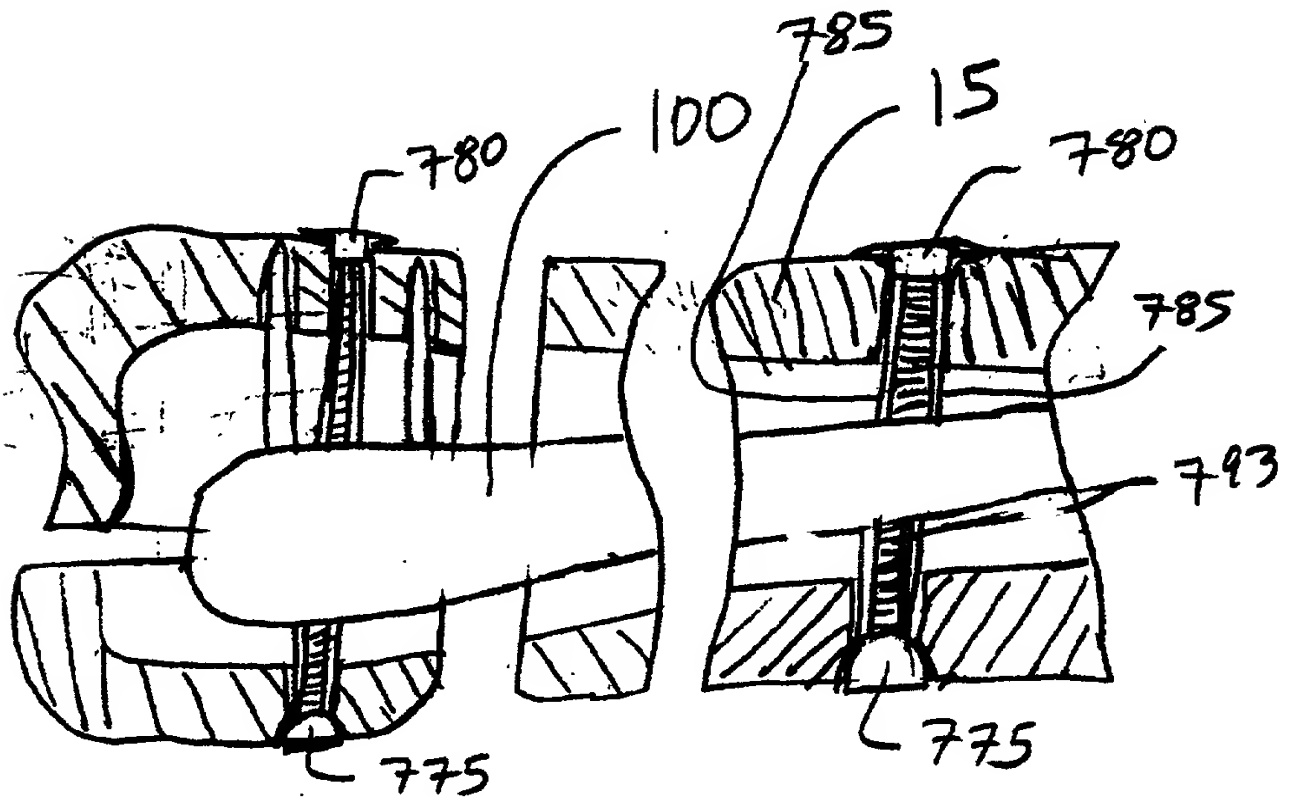

Fig. 37



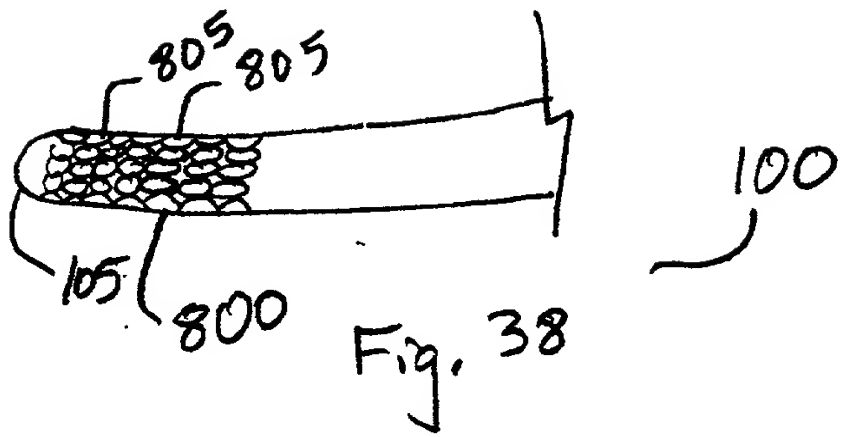

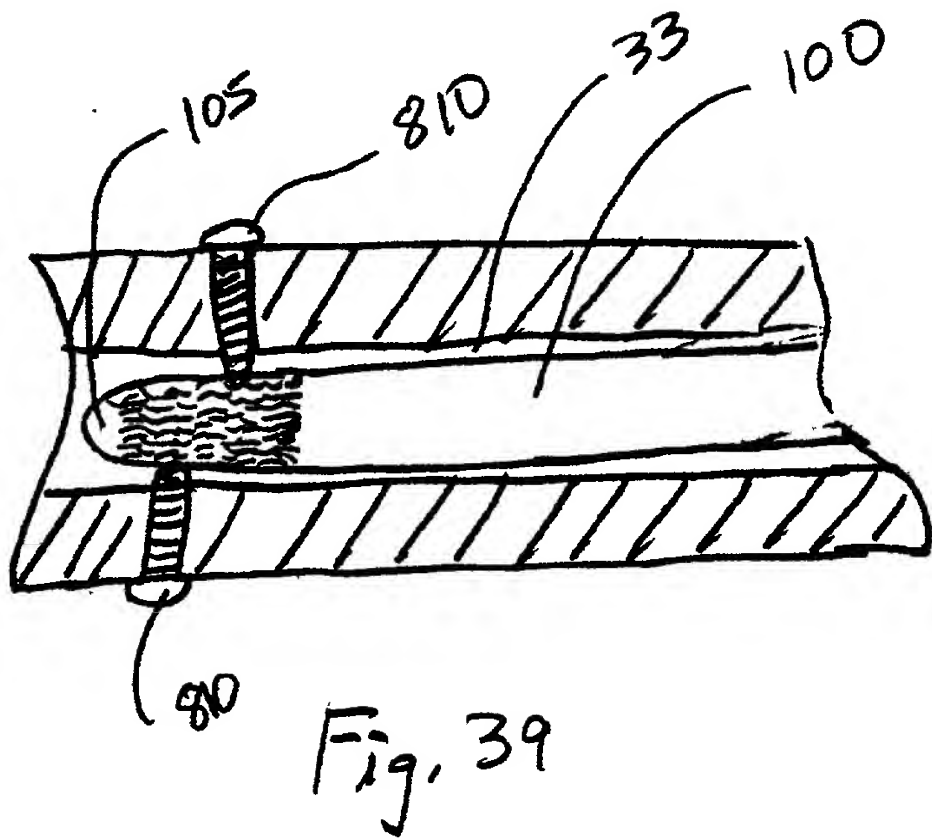

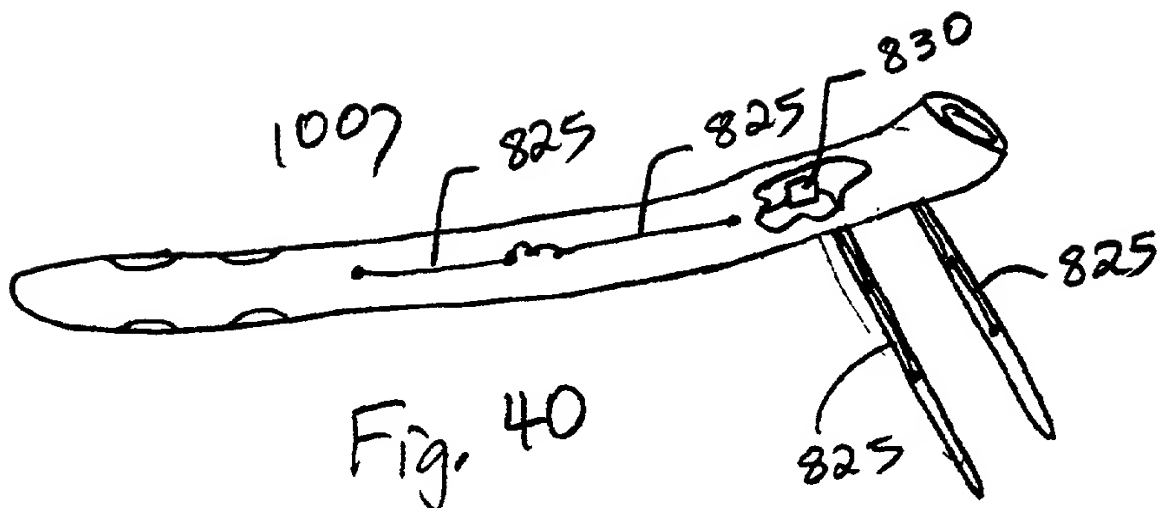

Fig. 40

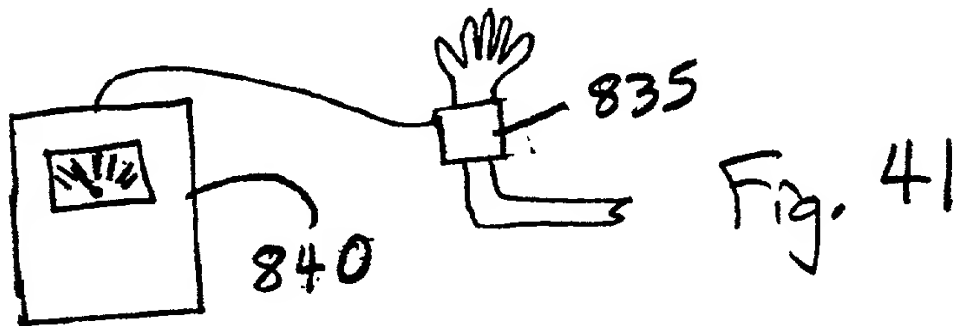

Fig. 41

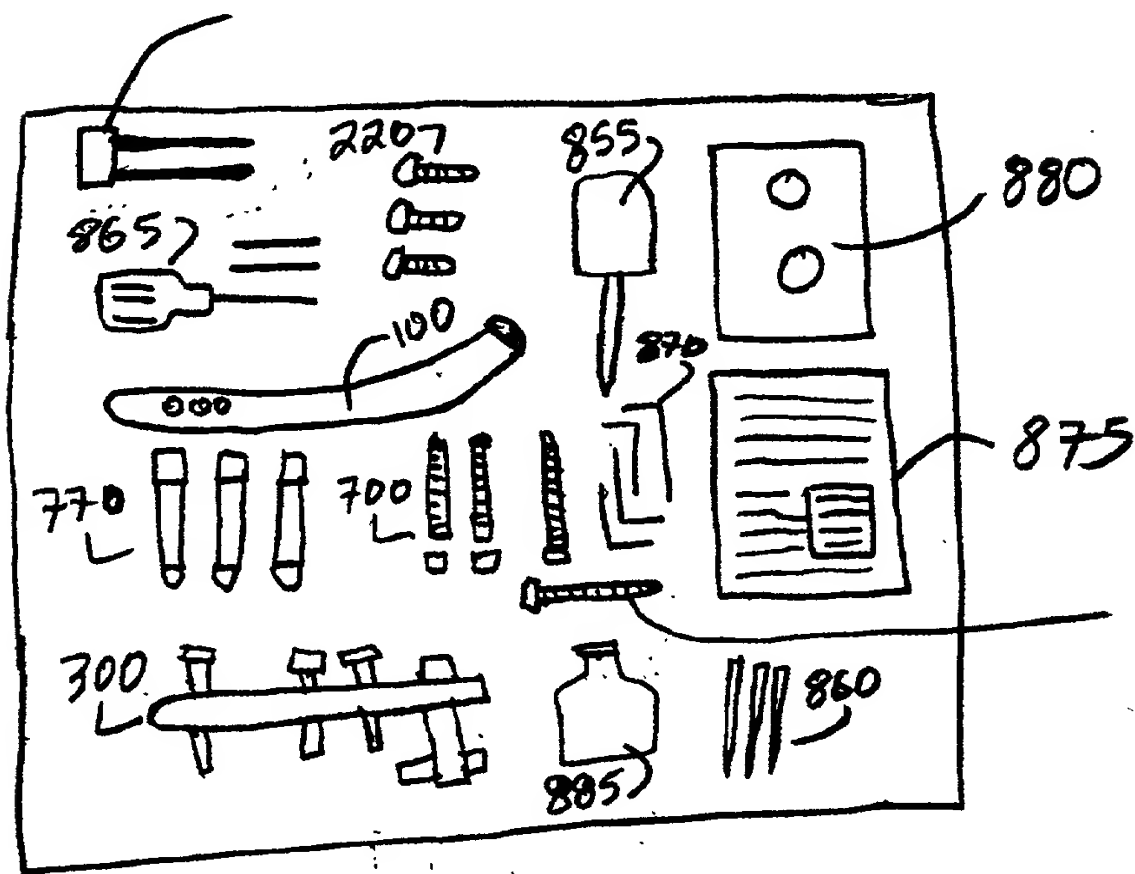

Fig. 42